

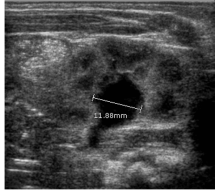

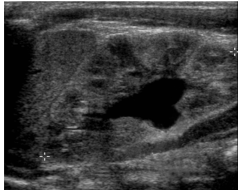
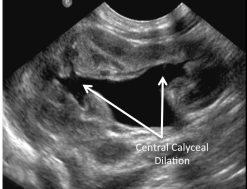
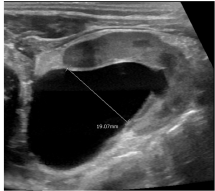

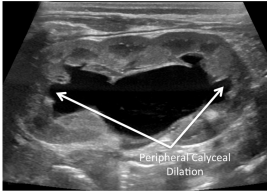
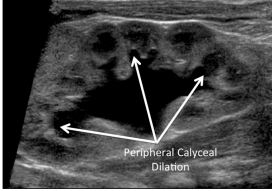

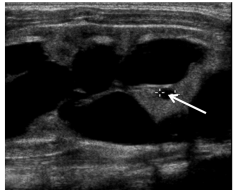
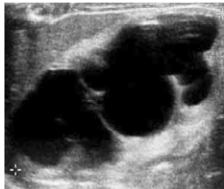
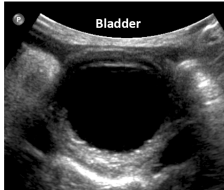


UTD CLASSIFICATION

Ultrasonographic Postnatal Presentation

Transverse		Sagittal	Description
	NORMAL		AP RPD < 10 mm without urinary tract abnormality
 	P1	 	AP RPD 10 to < 15 mm and/or Central calyceal (infundibular) dilation
 	P2	 	AP RPD > 15 mm and/or Peripheral calyceal dilation
 	P3	 	Ureteral dilation Abnormal renal echogenicity Renal cysts Bladder abnormality (scans are from different patients)

UTD: Urinary Tract Dilation AP RPD: Antero-Posterior Renal Pelvic Diameter

"Central calyceal" = infundibula

Adapted from *J Pediatr Urol* (2014) 10:982-98 with thanks to Drs Chow & Nguyen